SEBORRHEIC KERATOSIS

SKIN BARNACLES



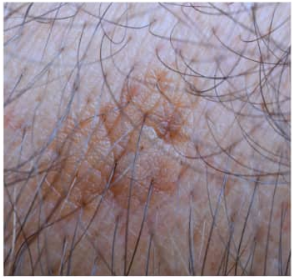

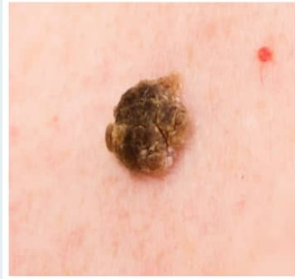

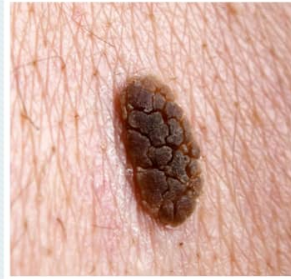

LIFEPATHDOC.COM



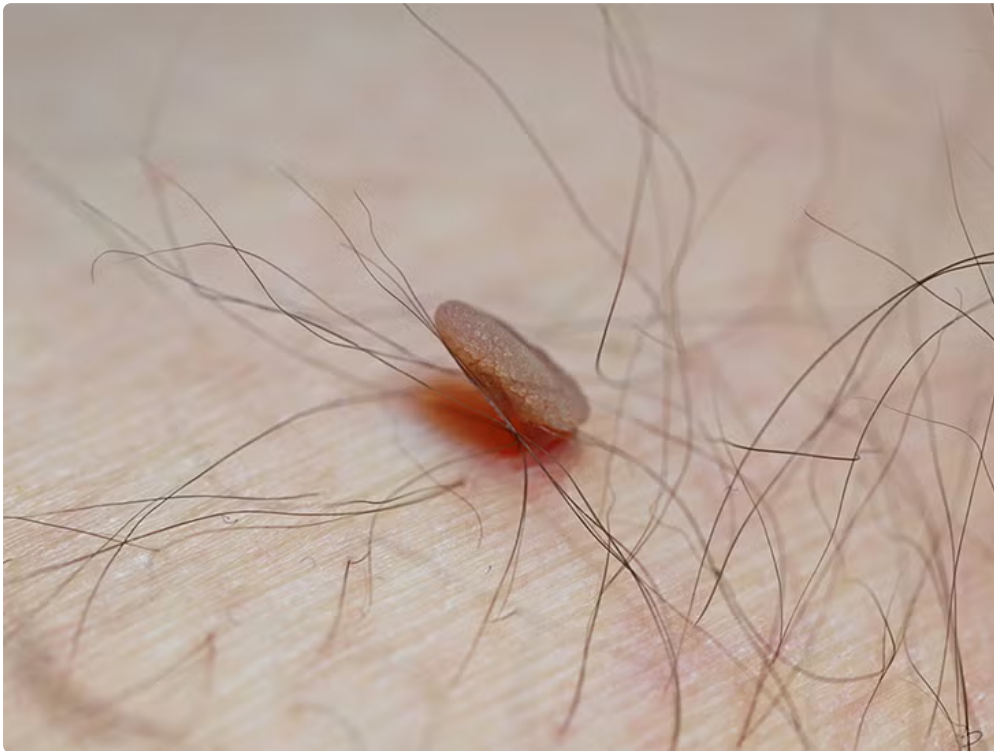

When To Be Concerned About A Brand-new Skin Lesion They are generally of mixed color, including pink, red, tan, and brown. Benign lesions of the skin are non-cancerous developments that establish due to aspects such as aging, genes, sunlight exposure, or small skin injury. Although they are not harmful, they might change in look or come to be uneasy over time. These problems usually suggest an aesthetic trouble rather than a risk to your health. Meet our professional dermatologists in West Palm Coastline, committed to providing customized care and advanced treatments to assist you attain healthy, glowing skin. Extra major kinds of skin impact the deeper layers of the skin and call for even more substantial treatment. Skin sores are any kind of spot of the skin with a various appearance from the surrounding skin. These commonly establish in areas with significant sun direct exposure. Many moles can dim after direct exposure to the sun, however it is important to note that these moles are not precancerous sores. Rather, they are just the result of melanocytes, or gathered cells in the skin, that

produce the darker pigmentation. If you have any type of sores on your skin that you can not explain, it's wise to see a healthcare provider.

How To Choose In Between Surgery And Radiation For Prostate Cancer

What do cancerous lesions seem like?

Although skin cancer cells lesions might bleed, itch, or trigger pain, several malignant growths cause no abnormal feelings whatsoever. This is why it's so essential to know the early signs of skin cancer and timetable normal testings & #x 2014; specifically if you' have actually noticed a new, uncommon development on your skin.

While many moles are safe, it's necessary to check them for any type of changes that might show a trouble.

[Cryosonic's fast and painless mole removal](#) Premalignant skin sores are irregular growths that are not yet cancerous however have the prospective to become skin cancer in time if left neglected. Early identification and therapy are key to stop progression.

- Understanding more about precancerous skin growths can aid you avoid developing skin cancer in the future.
- Like seborrheic keratoses, they're pain-free unless irritated by clothing or jewelry.
- While cancer malignancy is commonly treatable when caught in its onset, it can come to be deadly if left without treatment.

Malignant Skin Sores: What Are The Indication To Look For?

Although sebaceous hyperplasia postures no health dangers, these sores periodically look comparable to basic cell skin cancers. Specialist clinical examination makes certain an appropriate medical diagnosis and ideal management recommendations. Look for areas which contain multiple tones of brown, black, red, white, blue, or pink, as this variation might signify malignant adjustments occurring within the skin cells. Shade adjustments in existing moles must also prompt an expert evaluation. Irregular moles seldom require to be removed as long as they do not show any one of the modifications noted above, in which they might be precancerous moles and need to be eliminated right away.

That Is At Greater Risk?

The size and shape of the growth can differ significantly, however a lot of are a couple of millimeters in size. It normally takes place in fair elderly adults with a background of significant sun direct exposure. Common benign skin sores of melanocytic beginning consist of the ephelis, lentigo simplex, and melanocytic naevus (mole).

Request an examination with among our skin oncologists to find out about your specific medical diagnosis and the next actions for therapy. Related to actinic keratosis, actinic cheilitis is a precancerous problem that typically appears on the lower lips. Scaly spots or consistent roughness of the lips may be present. Much less usual signs include swelling of the lip, loss of the sharp boundary between the lip and skin, and noticeable lip lines. Actinic cheilitis may develop into invasive squamous cell carcinoma if not treated. This is particularly essential for lesions that begin hemorrhaging, create discomfort, or exhibit irregular borders or varied pigmentation patterns. The main issue regarding seborrheic keratoses comes when they create a deep brownish color, as this coloring can sometimes look similar to hazardous cancer malignancy skin cancers.